

# 6.2 The Blood System

# **Question Paper**

Course	DP IB Biology
Section	6. Human Physiology
Торіс	6.2 The Blood System
Difficulty	Easy

Time allowed:	10
Score:	/5
Percentage:	/100

Fave My Exams Head to <u>savemy exams.co.uk</u> for more a we some resources

### Question 1

Which statement puts the blood vessels into increasing order of lumen diameter (interior diameter)?

A. capillary  $\rightarrow$  artery  $\rightarrow$  arteriole  $\rightarrow$  aorta

B. arteriole  $\rightarrow$  artery  $\rightarrow$  capillary  $\rightarrow$  aorta

- C. aorta  $\rightarrow$  artery  $\rightarrow$  arteriole  $\rightarrow$  capillary
- D. capillary  $\rightarrow$  arteriole  $\rightarrow$  artery  $\rightarrow$  aorta

[1mark]

#### Question 2

Which are chambers of the heart?

I. Atrium II. Aorta III. Ventricle IV. Lumen

A. I and III

B.I,II and III

C.III and IV

D. I and II

[1 mark]

Page 2 of 4

**Fave My Exams** Head to <u>savemy exams.co.uk</u> for more a we some resources

## **Question 3**

Which shows the correct links between tissues within blood vessels and their modes of action?



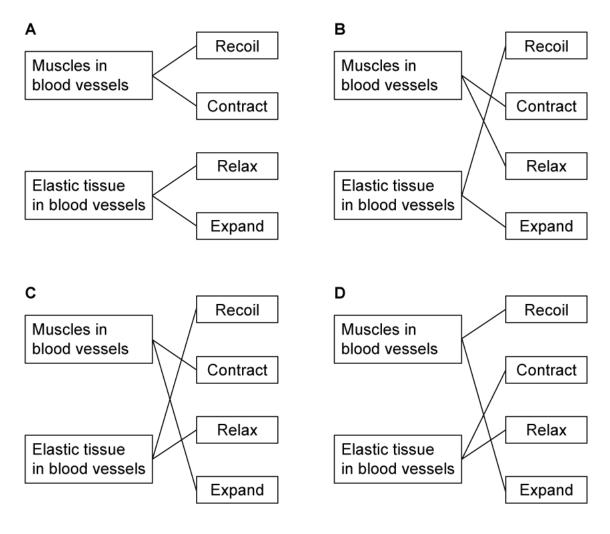

[1mark]

#### **Question 4**

Which statement about the human circulatory system is FALSE?

- A. The double circulatory system is a closed loop.
- B. In the double circulatory system, blood passes through the heart twice on each full circuit of the body.
- C. Blood bathes the cells in each organ that it is supplied to.
- D. The systemic circulation loop supplies blood to all the major body organs including the brain.

[1mark]



#### **Question 5**

Which describes the sequence of chambers and vessels through which blood flows after it has left the vena cava, on its way to the lungs?

- A. right atrium  $\rightarrow$  right ventricle  $\rightarrow$  pulmonary artery  $\rightarrow$  lungs
- B. left atrium  $\rightarrow$  left ventricle  $\rightarrow$  pulmonary artery  $\rightarrow$  lungs
- C. right atrium  $\rightarrow$  right ventricle  $\rightarrow$  aorta  $\rightarrow$  lungs
- D. left atrium  $\rightarrow$  left ventricle  $\rightarrow$  pulmonary vein  $\rightarrow$  lungs

[1mark]